CASE REPORT – OPEN ACCESS

International Journal of Surgery Case Reports xxx (2013) xxx-xxx

EI SEVIED

Contents lists available at ScienceDirect

International Journal of Surgery Case Reports

journal homepage: www.casereports.com



45

46

50

51

52

53

54

55

Laparoscopic sleeve gastrectomy for a two-and half year old morbidly obese child*

3 Q1 Mohammed Al Mohaidly a,*, Ahmed Suliman a, Horia Malawi b

- ^a Department of Pediatric Surgery, Prince Sultan Military Medical City, Riyadh 11159, Saudi Arabia
- ^b Department of Pediatrics, Prince Sultan Military Medical City, Riyadh 11159, Saudi Arabia

ARTICLE INFO

Article history:

Received 15 April 2013

Received in revised form 13 June 2013

12 **Q2** Accepted 10 July 2013 Available online xxx

Keywords:

5 Laparoscopic sleeve gasttrectomy

16 Child

17 Morbid obesity

18 BMI reduction

ABSTRACT

INTRODUCTION: Laparoscopic sleeve gastrectomy (LSG) is an accepted technique in bariatric surgery for reducing obesity. Recent reports indicate it to be effective even in children but it has not been tried in very young children.

PRESENTATION OF CASE: We report here a case of a 2 and half years old child subjected to LSG for his morbid obesity and associated obstructive sleep apnea and bowing of legs. LSG was performed after investigations ruled out hereditary or genetic causes of obesity. The procedure was well tolerated without any complications and 2 months post surgery, the obstructive sleep apnea decreased substantially. The child was followed up for two years. At the last follow up BMI was drastically reduced from a pre surgical value of $41.1-24\,\mathrm{kg/m^2}$ at 24 months post surgery.

DISCUSSION: Prior to our report the youngest child to undergo sleeve gastrectomy was 5 years old from Saudi Arabia. We observed LSG to be safe and effective in reducing obesity and related co morbidities in a two and half year's old child.

CONCLUSION: The results suggest that LSG can be a safe and effective alternative for weight control in morbidly obese children even of less than 3 years of age. However more studies and long term follow up is essential for monitoring the growth and development of children subjected to LSG.

© 2013 The Authors. Published by Elsevier Ltd on behalf of Surgical Associates Ltd. All rights reserved.

1. Introduction

Obesity among children is a worldwide problem. It is not only associated with preventable long term health conditions such as hypertension, type 2 diabetes mellitus (DM), dyslipidemia, obstructive sleep apnea (OSA), and orthopedic complications but also results in serious psychosocial complications. Recent studies suggest that obesity and overweight even in children less than two years of age is associated with early morbidity. Overweight and obese toddlers (<2 years of age), as compared to normal weight children were observed to have more admissions as well as a larger number of repeated admissions, development delays and high incidence rates of respiratory morbidity such as snoring, asthma and stridor. Therefore reducing obesity in young children is essential to reduce morbidity and also since obesity during childhood leads to obesity in adulthood.

Severely obese children with co morbidities and those who do not respond to life style changes and pharmacotherapy get benefit from bariatric surgery. Laparoscopic Sleeve Gastrectomy (LSG) is gaining acceptance for the treatment of morbid obesity under several indications. As LSG proved to be effective in the short-term in achieving considerable weight loss, it has been proposed by some to be used solely as a bariatric procedure. Recent reports show that morbid obesity and the associated co morbidities were successfully managed by LSG even in children of 5 and 6 years of age. However to our knowledge LSG has never been tried in very young age children.

We present here probably the first case report of the successful management of a two and a half year old morbidly obese boy with sleep apnea and bowing of legs with laparoscopic sleeve gastrectomy.

2. Case report

This two-year-and-a-half old boy was referred from the pediatric endocrinologist as a case of morbid obesity for surgical assessment and management. His parents' main complaint was an abnormal increase in weight, snoring and apneoic attacks during sleep requiring them to closely monitor his sleep. He was a product of an uneventful delivery with a birth weight of 3 kg. He was breast fed for 2 months and continued on formula milk up to one year of age. Supplementary food was introduced at 9 months (as

ahmedsibrahim@hotmail.com (A. Suliman), hmawlawi@psmmc.med.sa (H. Malawi).

2210-2612/\$ – see front matter © 2013 The Authors. Published by Elsevier Ltd on behalf of Surgical Associates Ltd. All rights reserved. http://dx.doi.org/10.1016/ji.ijscr.2013.07.033

Please cite this article in press as: Mohaidly MA, et al. Laparoscopic sleeve gastrectomy for a two-and half year old morbidly obese child. *Int J Surg Case Rep* (2013), http://dx.doi.org/10.1016/j.ijscr.2013.07.033

 $^{^{\}dot{\gamma}}$ This is an open-access article distributed under the terms of the Creative Commons Attribution License, which permits unrestricted use, distribution and reproduction in any medium, provided the original author and source are credited.

^{*} Corresponding author at: Pediatric Surgery Department, Prince Sultan Military Medical City, P.O. Box 7897, Riyadh 11159, Saudi Arabia. Tel.: +966 4777714x24819. F-mail addresses: almohaidly@gmail.com (M.A. Mohaidly).

2

70

71

72

73

74

75

76

77

78

80

81

82

M.A. Mohaidly et al. / International Journal of Surgery Case Reports xxx (2013) xxx-xxx

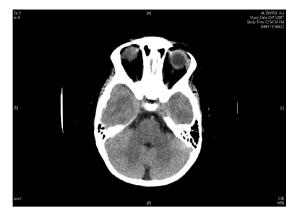

Fig. 1. Computed tomography of the brain.

father mentioned). He was well until 6 months of age, when the parents noticed he was looking chubby and overweight, his weight was 9.7 kg; they sought medical advice at 8 months of age. At presentation to the endocrinologist he was 14 months of age with a weight of 21.3 kg (BMI = 29 kg/m^2). He was started on diet and medical management and all his hormonal and chromosomal work up was normal and there was no change in the milestones. The patient had no family history of morbid obesity or genetic abnormality. CT scan of the brain also showed no other causes of obesity such as pituitary or cerebellar tumor (Fig. 1). All attempts to control weight increase through diet and medical control failed and within 4 months his weight increased by eight kilograms (29.3 kg, BMI = 33 kg/m²). Although the parents were informed about the importance of a strict dietary regimen a full compliance cannot be ascertained mainly due to the different socio cultural habits and the absence of the practice of calculating the calorific value of the diet.

The increase in weight was associated with obstructive sleep apnea symptoms and bowing of the legs. When he was presented to the surgical clinic, he was 29.4 kg with a BMI of $36\,\mathrm{kg/m^2}$ and he was on 12.5 mcg of L-thyroxin. The patient had another trial of medical management and was referred to the obesity clinic for further dietary management. However, his obstructive sleep symptoms instead of improving showed an increase in frequency and after 18 months of therapy (weight = $33\,\mathrm{kg}$, BMI = $41\,\mathrm{kg/m^2}$) (Figs. 2 and 3), he was admitted for a LSG which was performed in April 2010. Due to an increase in the episodes of apnea and also due to the difficulty in intubation preoperative endoscopy could not be performed.

A 32 F bougie was used and gastrectomy was started 3 cm proximal to pylorus and carried up to 15 cm lateral to angle of his and $\,$

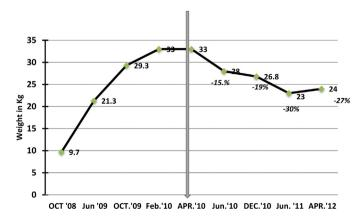

Fig. 2. Body weight pre and post LSG.

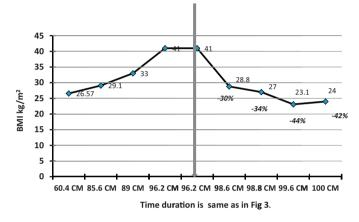

Fig. 3. Body mass index pre and post LSG.

about 1 cm away from the bougie to avoid tension on the suture line. The gastric sleeve was closed using Eshelon staple (60 mm), and was reinforced with Seam guard. After the occlusion, insufflations of the stomach were performed using methylene blue and no leak was detected. Post operative follow up also showed no leaks or bleeding. Low-molecular-weight heparin (LMWH) was initiated after surgery and discontinued after he started adequate mobilization on day 3 post surgery. Post operative day 5 contrast study of the upper GI tract showed normal opacification of the remaining stomach and no leak from anastomoses site (Fig. 4). The patient was started orally on liquids five days post-operation and progressed to

93

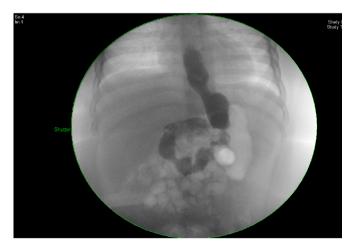

Fig. 4. Post-operative day 5 upper GI contrast study.

Please cite this article in press as: Mohaidly MA, et al. Laparoscopic sleeve gastrectomy for a two-and half year old morbidly obese child. *Int J Surg Case Rep* (2013), http://dx.doi.org/10.1016/j.ijscr.2013.07.033

135

136

137

138

139

140

141

142

143

144

145

146

147

148

149

M.A. Mohaidly et al. / International Journal of Surgery Case Reports xxx (2013) xxx-xxx

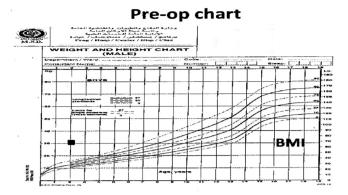

Post-op chart

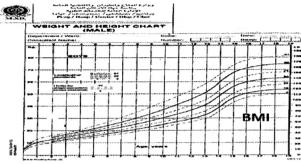

Fig. 5. Pre and post operative BMI Charts.

pureed diet. Post surgery, the child was put on anti reflux medication and was evaluated with an upper GI study after three months and the medication was stopped. However no complain of reflux was observed during this period and also during the subsequent follow ups.

A reduction of 15% in body weight and 30% in BMI was observed at 2 months follow up post LSG and the obstructive sleep symptoms were considerably resolved. At the last follow up, 24 months after LSG, a considerable reduction in the body weight (27%; from 33 kg to 24 kg) and BMI (41.46%; from 41 kg/m² to 24 kg/m²), was recorded (Figs. 2 and 3). One of the limitations of this report is that the parents of the child did not comply with the provided instruction/s and more often showed a tendency to miss appointments and hence a regular time bound follow up was not possible (Fig. 5). Normalization in the pre surgical high levels of TSH and triglycerides was observed at six months post LSG. Full blood count, thyroid function test, liver function test, kidney function test, blood glucose, cortisol, growth hormone and blood electrolytes were all within normal limits at the last follow up at 24 months post LSG (Tables 1 and 2).

3. Discussion

101

102

103

104

105

106

107

108

109

110

111

112

113

114

115

116

117

118

120

121

122

123

124

125

126

127

128

129

130

132

In recent years there has been renewed interest in the surgical treatment of morbid obesity in concomitance with the epidemic of obesity and application of the laparoscopic techniques to the field of bariatric surgery as well. Among the different approaches of bariatric surgery, LSG is being used both as a staged and stand alone procedure in adults. Bariatric surgery has also been suggested to result in sustained and clinically significant weight loss in pediatric patients with morbid obesity but with a potential for serious complications. However the importance of bariatric surgery for reducing obesity in children is being increasingly realized. 6,11,15,16

We observed LSG to be safe and effective in reducing obesity and related co morbidities in the two years and 6 months old child. The procedure was well tolerated and the child was followed up for 24

Table 1 Preoperative investigations.

Parameters	Level/s		
FBS	5.8 mmol/L		
HBA1C	5.6 mmol/L		
Cholesterol	4.01		
Triglyceride	2.40 high		
FT4	16.4 (12–22) pmol/L		
TSH	7.080 H (0.27-4.2)		
25 Hydroxy Vitamin D	33.3 L		
Ferritin	15 L		
Iron	5 L		
T.I.B.C	59 N		
Corrected calcium	Normal		
Inorganic phosphate	Normal		
Alkaline phosphatase	Normal		
Prolactin	Normal		
Cortisone	Normal		
GH	Normal		
Serum insulin	Normal		
C-peptide	Normal		
Calcium	Normal		
CBC	Normal		
U&E	Normal		
LFTs	Normal		

Table 2 Post operative investigations.

	2010 October	2011 March	2011 October	2012 March
FBS Ferritin U&E LFTs Cholesterol Triglyceride FT4 TSH Prolactin Cortisone GH	Normal 20 L Normal	Normal		
Iron 25 Hydroxy Vitamin D Calcium T.I.B.C		Normal		
Corrected calcium Inorganic phosphate Alkaline phosphatase				

months without any complications and normal milestones. Prior to our report the youngest child to undergo sleeve gastrectomy was a 5 years old from Saudi Arabia.⁶

Data from other recent studies also show a positive outcome in children undergoing LSG surgery for morbid obesity and the associated co morbidities. Till et al. 12 performed LSG in a pediatric series of 4 patients with a mean age of 14.5 years and at 12 months follow up no complications including malnutrition or vitamin deficiency were observed. Furthermore a significant improvement in the associated co morbidities such as Type 2 diabetes, hypertension etc. was observed. An earlier study has also shown a reduction in body weight and related co morbidities in a 6 years old child following LSG.¹⁷ A very recent review of LSG performed on 108 obese children and young adults by a single surgeon in Saudi Arabia also showed LSG to be fairly effective in short term weight loss in more than 90% of pediatric patients and resolution of 70% of co-morbid problems associated with obesity.⁶ Beneficial effects of LSG in the form of reduction of BMI from 42 kg/m² to 28 kg/m² and resolving of knee pain were also observed in a 10 years old child suffering with morbid obesity and Blount's disease (tibia vara).¹⁰ A more recent study also showed the successful reduction of

Please cite this article in press as: Mohaidly MA, et al. Laparoscopic sleeve gastrectomy for a two-and half year old morbidly obese child. Int J Surg Case Rep (2013), http://dx.doi.org/10.1016/j.ijscr.2013.07.033

156

157

158

159

160

161

162

163

164

165

166

167

168

169

170

171

172

173

176

177

178

179

180

181

183

184

185

186

187

189

190

192

193

194

195

196

197

M.A. Mohaidly et al. / International Journal of Surgery Case Reports xxx (2013) xxx-xxx

morbid obesity and associated obstructive sleep apnea, acanthosis nigricans and hypertension by LSG in a young patient.⁸

Besides weight loss and metabolic benefits, bariatric procedures including LSG has wider implications and are associated with improving the quality of life by reversing/reducing several obesity related co morbidities such as obstructive sleep apnea. We observed that the problem of obstructive sleep apnea was considerably reduced within 2 months of the procedure. Earlier studies both in adults and children have also shown a reduction in the prevalence of obstructive sleep apnea in obese patients following bariatric surgeries. 6–8,19,20

Serum proteomic and metobonomic profiling after LSG in children and adolescents has revealed that it leads to changes in amino acids and in lipid metabolism and decrease in obesity related biomarkers.²¹ These biomarkers will help in providing measures for monitoring therapy and the induced physiological changes following LSG.²¹

The reduction in the BMI and the associated co morbidities in the child post gastrectomy, lack of complications at two years follow up and normal milestones suggest that gastrectomy is safe and can be performed in young children to reduce BMI and the associated co morbidities. However a potential disadvantage of LSG is its irreversibility and the lack of proper understanding of the consequences by the young children. Therefore a very honest and open discussion with the parents regarding the permanence and irreversible nature of the procedure is essential during the decision making process.

4. Conclusion

LSG may be used in very young children provided they have comorbidities and no improvement with medical and conservative multidisciplinary management. In our patient, the weight reduction was significant and his associated symptoms resolved with time indicating its safety and efficacy.

Conflict of interest

The authors declare that there is no conflict of interest in undertaking this study.

Funding

None.

Ethical approval

Written consent was obtained from the patient for publication of this case report and accompanying images. A copy of the written consent is available for review by the Editor-in Chief of International Journal of Surgery Case Reports.

Author contributions

All the authors have contributed in this study. Dr. Al Mohaidly and Dr. Suliman were involved in carrying out the surgery and follow up. Dr. Mawlawi was involved in the medical management of the patient before and after surgery and the follow up. All the authors were involved in data collection and analysis.

The authors acknowledge Dr. Abdulrahman Al Asmari for his support and review of the manuscript.

Acknowledgement

The authors are thankful to Dr. Abdulrahman Al Asmari and Dr. Mohammed Arshaduddin for their help and support.

References

- 1. Wang Y, Lobstein T. Worldwide trends in childhood overweight and obesity. *Int I Pediatr Obes* 2006; **1**(1):11–25.
- Choudhary AK, Donnelly LF, Racadio JM, Strife JL. Diseases associated with child-hood obesity. AJR 2007;188:1118–30.
- Speiser PW, Rudolf MC, Anhalt H, Camacho-Hubner C, Chiarelli F, Eliakim A, Freemark M, Gruters A, Hershkovitz E, lughetti L, Krude H, Latzer Y, Lustiq RH, Pescovitz OH, Pinhas-Hamiel O, Rogol AD, Shalitin S, Sultan C, Stein D, Vardi P, Werther GA, Zadik Z, Zuckerman-Levin N, Hochberg Z. Childhood obesity. J Clin Endocrinol Metab 2005;90(3):1871–87.
- Shibli R, Rubin L, Akons H, Shaoul R. Morbidity of overweight (<85th percentile) Q3 218 in the First years of life. Pediatrics 2008;122:267–72.
- The NS, Suchindran C, North KE, Popkin BM, Gordon-Larsen P. Association of adolescent obesity with risk of severe obesity in adulthood. JAMA 2010;304(November (18)):2042–7.
- Al Qahtani AR, Antonisamy B, Alamri H, Elahmedi M, Zimmerman VA. Laparoscopic sleeve gastrectomy in 108 obese children and adolescents aged 5–21 years. Ann Surg 2012;256:266–73.
- Dan D, Harnanan D, Seetahal S, Naraynsingh V, Teelucksingh S. Bariatric surgery in the management of childhood obesity: should there be an age limit? Obes Surg 2010;20:114–7.
- 8. Garness RL, Zarroug AE, Kumar S, Swain JM. Laparoscopic sleeve gastrectomy in a pediatric patient. Surg Laparosc Endosc Percutan Tech 2012;22:e112-4.
- Shi X, Karmali S, Sharma AM, Birch DW. A review of laparoscopic sleeve gastrectomy for morbid obesity. Obes Surg 2010;20:1171–80.
- 10. Baltasar A, Serra C, Bou R, et al. Sleeve gastrectomy in a 10-year-old child. *Obes Surg* 2008;**18**:733–6.
- 11. Baltasar A, Serra C, Perez N. Laparoscopic sleeve gastrectomy: a multi-purpose bariatric operation. *Obes Surg* 2005;**15**(8):1124–8.
- Till H, Bluher S, Hirsch W, Kiess W. Efficacy of laparoscopic sleeve gastrectomy (LSG) as a stand-alone technique for children with morbid obesity. Obes Surg 2008:18:1047-9.
- 13. Polymeris A. The pluses and minuses of bariatric surgery for morbid obesity: an endocrinological perspective. *Hormones* 2012;**11**(3):233–40.
- 14. Gogakos A, Tzotzas TC, Krassas GE. Recent concepts of pharmacotherapy and bariatric surgery for childhood obesity: an overview. *Pediatr Endocrinol Rev* 2009;**7**(December (2)):3–14.
- Treadwell JR, Sun F, Schoelles K. Systematic review and meta-analysis of bariatric surgery for pediatric obesity. Ann Surg 2008;248:763–76.
- Al Qahtani AA. Laparoscopic adjustable gastric banding in adolescent: safety and efficacy. J Pediatr Surg 2007; 42:894–7.
- Dan D, Harnanan D, Singh Y, Hariharan S, Naraynsingh V, Teelucksingh S. Effects of bariatric surgery on type-2 diabetes mellitus in a Caribbean setting. *Int J Surg* 2011;9(5):386–91.
- Chouillard EK, Karaa A, Elkhoury M, Greco VI. Laparoscopic Roux-en-Y gastric bypass versus laparoscopic sleeve gastrectomy for morbid obesity: case-control study. Surg Obes Relat Dis 2011.
- 19. Buchwald H, Avidor Y, Braunwald E, et al. Bariatric surgery: a systematic review and meta-analysis. *JAMA* 2004;**292**:1724–37.
- Grunstein RR, Stenlof K, Hedner JA, Peltone M, Karason K, Sjostrom L. Two year reduction in sleep apnea symptoms and associated diabetes incidence after weight loss in severe obesity. Sleep 2007; 30:703–10.
- 21. Oberbach A, von Bergen M, Bluher S, Lehmann S, Till H. Combined serum proteomic and metabonomic profiling after laparoscopic sleeve gastrectomy in children and adolescents. *J Laparoendosc Adv Surg Tech A* 2012;**22**(March (2)):184–8.

Open Access

This article is published Open Access at sciencedirect.com. It is distributed under the IJSCR Supplemental terms and conditions, which permits unrestricted non commercial use, distribution, and reproduction in any medium, provided the original authors and source are credited.

201

202

203

204

205

206

207

208

209

210

211

212

213

214

215

216

217

221

222

223

225

226

227

229

231

232

235

236

237

238

239

240

241

242

243

244

245

246

247

248

249

250

251

252

253

254

255

256

257

258

259

260

261

262